Appendicectomy for Complicated Appendicitis in Small Children-Open or Laparoscopic?

Shandip K Sinha, Pranay Gupta, Rajat Piplani, Rakesh Handa Senior Consultants Pediatric Surgery, Department of Pediatric Surgery Madhukar Rainbow Children Hospital, New Delhi, India

ABSTRACT

Laparoscopy for complicated appendicitis is still controversial in small children. This article discusses about our approach of management of complicated appendicitis in small children followed by a review of literature, comparing open with laparoscopic appendicectomy for complicated appendicitis. This small case series discusses about our approach in management of these cases in terms of choosing the operative technique and short term results. A review of English literature is also presented in which the results of laparoscopic appendicectomy in children are compared with open appendicectomy.

Conclusion: laparoscopic appendicectomy should be considered for complicated appendicitis in small children, who has minimal abdominal distention, by an experienced laparoscopic surgeon if available.

Key words: Pediatric laparoscopy, complicated appendicitis, Laparoscopic appendicectomy.

Complicated appendicitis is defined as appendiceal phlegmon (simple inflammatory mass without pus located in bottom right of the appendix) or appendiceal abscess (pocket of pus surrounding an acutely inflamed and/or ruptured appendix).¹ The laparoscopic appendicectomy has been preferred means of management of complicated appendicitis, even in children.² However, because it is uncommon in children less than 5 years of age, most of the studies have been done in older children, with average age of 9- 10 years.³ It is expected that the small children, because of delayed diagnosis and unsuitable anatomy will have difficulty in performing laparoscopic appendicectomy for complicated cases.

Material and Methods

Case records of children with diagnosis of complicated appendicitis presented at Madhukar Rainbow children hospital, Delhi were reviewed. The review of the literature was performed in

Corresponding author Dr Shandip Kumar Sinha Madhukar Rainbow Children Hospital, New Delhi, India Mobile No.: +919810264850 E-mail: shandips@gmail.com February 2019 using the Medical Literature Analysis and Retrieval System Online (U.S. National Library of Medicine's life science database; MEDLINE), and Google[®] search. The MEDLINE search employed both "MeSH" (Medical Subject Heading) and "free text" protocols. Specifically, the MeSH search was conducted by combining the following terms retrieved from the MeSH browser provided by MEDLINE: Appendectomy/methods, Appendicitis/ diagnostic imaging, Appendicitis/epidemiology, Appendicitis/physiopathology, Appendicitis/surgery. Multiple free-text searches were performed applying singularly or in combination the following terms through all the fields of the records: complicated appendicitis, laparoscopic appendicectomy, pediatric appendicectomy. The related articles related to these searches generated by MEDLINE were also reviewed. Subsequently, the searches were pooled and all articles dealing with comparison between open and laparoscopic appendicectomy for complicated appendicitis in children were included and duplicates were excluded. The authors individually reviewed all the abstracts of the retrieved studies in order to select the papers that were relevant to the review topic. In addition, the reference lists of the included

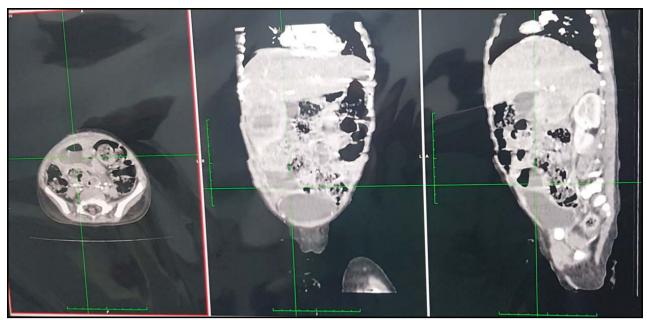

Figure 1: CECT showing collection in right iliac fossa with liver abscess.

papers were searched for any missing articles. After reviewing the studies, authors analyzed them for number of cases in each group, mean age in each group, conversion to open surgery, total complications, and intraabdominal abscess and wound related complications in each group. The short case summaries of cases are as follows:

Case 1

A 1 year 10 months female child was referred to us with complaints of fever, pain abdomen and abdominal distention not responding to antibiotics for last 10 days. Investigations done at our centre suggested liver abscess and small right iliac fossa collection. CECT suggested appendicular abscess with secondary liver abscess. (Figure 1). The decision was made for exploratory laparotomy, which showed dense adhesions of terminal ileal loop with appendix. Appendicectomy was done with lavage. The liver abscess was aspirated, which was solid and had minimal content. Post operative period was uneventful. Biopsy suggested complicated appendicitis. She was discharged on oral antibiotics after a week and she is doing well on approximately 6 month follow up.

Case 2

A 2 year male child presented with abdominal distention, fever and non passage of stool for 3 days.

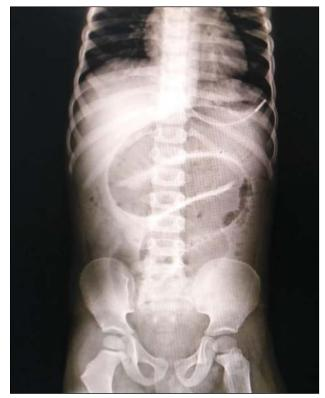

Figure 2: Plain X-ray showing adhesive obstruction necessitating laparotomy.

X ray abdomen suggested terminal ileal pathology with dilated loops of intestine. A diagnosis of acute

Authors with year of	No of patients		Mean age (years)		Conversion to open	Total complications		Intraabdominal abscess		Wound infection	
publication	LA	OA	LA	OA		LA	OA	LA	OA	LA	OA
Horwitz et al ⁵ ; 1997	34	22	10.3	8.1	7	15	4	11	2	4	1
Canty G et al6;2000	301	86	NR	NR	10	33	8	19	5	0	1
Lintula H et al 7;2002	13	12	10	11	0	2	0	1	0	0	0
Meguerditchian AN et al ⁸ ;2002	31	59	11.9	9.6	2	NR	NR	2	6	3	6
Ikeda H et al ⁹ ; 2004	22	22	10*	9*	1	5	6	4	0	2	5
Menezes M et al ¹⁰ ; 2008	54	64	10.5	10.5	1	5	10	3	5	2	3
Taqi E et al ¹¹ ;2008	68	213	12	9.4	1	NR	NR	3	10	1	20
Wang X et al ¹² ;2009	80	48	7.4	6.6	0	3	13	2	7	1	6
Nataraja RM et al ³ ;2012	182	193	11.6	10.9	8	NR	NR	15	19	NR	NR

Table 1: Comparative studies between o	pen and laparoscopic append	licitis for complicated appendicitis in children

LA- Laparoscopic Appendicectomy; OA- Open Appendicectomy;* median age; NR- Not Reported

abdomen was made and open laparotomy was done. It showed gangrenous appendix with pyoperitoneum. Appendicectomy with lavage was done. Post operative period was uneventful and he was discharged on day 5 of surgery. However he presented after 2 days with pus discharge from laparotomy wound. A provisional diagnosis of intraabdominal collection with burst abdomen was made and he was managed conservatively. He was discharged after a week. He again presented three months after surgery with acute adhesive intestinal obstruction for which laparotomy was done. (Figure 2). Adhesions were released and incisional hernia was closed. Now he is in follow up.

Case 3

A 5 years old female presented with history of pain abdomen, vomiting and fever for last 4 days. Investigations done outside, before referral had suggested appendicitis and when she presented to us, she had fever, pain abdomen along with tachypnea and tachycardia. There was mild abdominal distention with generalised tenderness. A decision to perform laparoscopic appendicectomy was taken. A 10mm umbilical and two working 5 mm ports were placed. There was perforation in appendix with generalises pus in abdominal cavity. (Figure 3) Appendicectomy was done long with lavage of abdominal cavity. A drain was also placed. Post operative period was uneventful. She was discharged on day 4 and presented after a week with superficial port site infection, which was drained. Now she is in follow up and asymptomatic.

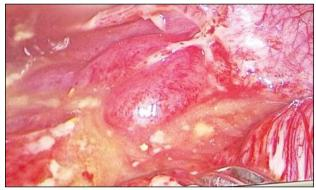

Figure 3: Appendicular perforation with abscess seen during Laparoscopy.

Case 4

A 3 years old male presented with history of pain abdomen, vomiting and fever for last 3 days. Investigations done showed appendicular perforation with free fluid in abdominal cavity. (Figure 4). He had fever, pain abdomen along with tachypnea and tachycardia. There was mild abdominal distention with generalised tenderness. There was perforation in appendix with generalises pus in abdominal cavity. Laparoscopic appendicectomy with lavage was done. Post operative period was uneventful. She was discharged on day 4 and presented after a week with superficial port site infection, which was drained. Now he is in follow up.

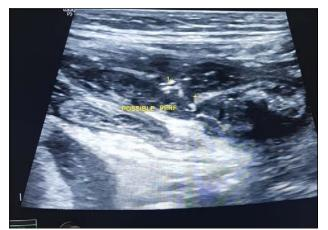

Figure 4: USG showing appendicular perforation with free fluid

Discussion

Laparoscopic appendicectomy is preferred by many pediatric surgeons because of its advantages namely, reduction in postoperative convalescence, reduced analgesic requirements and duration of hospital stay, in addition to improved visualization of the peritoneal cavity, decreased rate of misdiagnosis and superior cosmetic results. Its opponents cite increased operative cost, increased operative time, and concerns about a higher incidence of intraabdominal abscesses, particularly after perforated appendicitis as its demerit. In a meta analysis comparing open with laparoscopic appendicectomy in children, it was suggested that laparoscopic appendectomy in children reduces complications.⁴ However, the authors concluded that more highquality randomized trials are needed in which comparisons are also made based upon severity of appendicitis. A search of English literature showed nine studies in which these comparisons between open and laparoscopic approach for complicated appendicitis had been done. (Table 1). Most of these are non randomised trials and only one of them had done subset analysis of children less than 5 years of age.¹³ This is because it is rare to have appendicitis in small children, although they have more chances of being complicated. In these studies, although age range is 1 to 10 years, average age is 8 to 10 years. One interesting pattern in almost of these studies is that average age of open appendicectomy for complicated appendicitis is lower than laparoscopic

appendicitis, suggesting that for younger children, open appendicectomy is preferred for complicated appendicitis by many surgeons.

Smaller children, because of small abdominal cavity, are still a surgical challenge for a laparoscopic surgeon. If the inflammatory adhesions, edema and distention of gut because of ileus are considered, a very small working area is available for a surgeon in these cases. In two of our cases, because of these reasons, we straightway opted for open surgery rather than laparoscopic surgery. In the other two children, laparoscopy was selected as distention was not much and it was thought that we can get space for laparoscopy.

The other major advantage of laparoscopy is abdominal lavage, which can be done in all areas. One of the open surgery case, in spite of lavage, developed intraabdominal collection and burst abdomen. Although, it is difficult to make recommendation based upon single case, it is still controversial, whether open or laparoscopic appendicectomy has more chances of intraabdominal abscess. In a recent metaanalysis, laparoscopic appendicectomy in children were associated with lower incidence of wound infections and bowel obstruction, but the rate of intra-abdominal abscess was higher than open appendicectomy.14 Similar findings had been reported in smaller children also.13 None of our laparoscopic appendicectomy had intraabdominal abscess. In our series, open appendicectomy was associated with more complications namely wound infection and adhesive obstruction needing second laparotomy. Both the laparoscopic appendicectomy had superficial port site infection, which were managed by drainage. They responded well and scar in long run is minimal.

Decision to undertake open or laparoscopic appendicectomy in these small children is a decision a pediatric surgeon has to make. Appendicitis in smaller children less than 5 years has more chances of being complicated and has more chances of complications. Based upon these findings, younger children with complicated appendicitis were recommended to have open appendicectomy.¹³ However, in our opinion, if there is distention, chances of dense adhesions and inexperienced surgeon, then open laparotomy should be chosen. Otherwise laparoscopy is a fair option in these small children. It is well known that experience of surgeon in pediatric laparoscopy is an important determinant.¹⁵ The initial opposition to laparoscopy appendectomy were primarily because of increased vascular and bowel injuries, longer operating and setup times and fewer trained pediatric surgeons who can do laparoscopy, as there were no adult index case like laparoscopic cholecystectomy in children.¹⁶ These are related to training and experience. Surgeon not experienced in pediatric laparoscopy should not undertake these procedures, more so, in small children.

Conclusion

Laparoscopic appendicectomy should be considered for complicated appendicitis in small children, who has minimal abdominal distention, by an experienced laparoscopic surgeon if available. Open laparotomy should be done if such an expertise is not available.

Financial Support and Sponsorship: Nil Conflict of Interest: None

References

- Cheng Y, Xiong X, Lu J, Wu S, Zhou R, Cheng N. Early versus delayed appendicectomy for appendiceal phlegmon or abscess. Cochrane Database of Systematic Reviews 2017, Issue 6. Art. No.: CD011670.
- 2. St Peter SD, Aguayo P, Fraser JD, et al. Initial laparoscopic appendectomy versus initial nonoperative management and interval appendectomy for perforated appendicitis with abscess: a prospective, randomized trial. J Pediatr Surg 2010;45:236–240.
- Nataraja RM, Teague WJ, Galea J, Moore L, Haddad MJ, Tsang T, Khurana S, Clarke SA. Comparison of intraabdominal abscess formation after laparoscopic and open appendicectomies in children. J Pediatr Surg. 2012; 47:317-21

- 4. Aziz O, Athanasiou T, Tekkis PP, et al. Laparoscopic versus open appendectomy in children: a meta-analysis. Ann Surg 2006;243:17-27.
- Horwitz JR, Custer MD, May BH, Mehall JR, Lally KP. Should laparoscopic appendectomy be avoided for complicated appendicitis in children? J Pediatr Surg.1997 Nov;32(11):1601-3.
- 6. Canty T, Collins D, Losasso B, et al. Laparoscopic appendectomy for simple and perforated appendicitis in children: the procedure of choice? J Pediatr Surg 2000;35:1582-5.
- Lintula H, Kokki H, Vanamo K, Antila P, Eskelinen M. Laparoscopy in children with complicated appendicitis. J Pediatr Surg. 2002;37:1317-20.
- 8. Meguerditchian AN, Prasil P, Cloutier R, et al. Laparoscopic appendectomy in children: a favorable alternative in simple and complicated appendicitis. J Pediatr Surg 2002;37:695-8.
- Ikeda H, Ishimaru Y, Takayasu H, Okamura K, Kisaki Y, Fujino J. Laparoscopic versus open appendectomy in children with uncomplicated and complicated appendicitis. J Pediatr Surg. 2004;39:1680-5.
- 10. Menezes M, Das L, Alagtal M, et al. Laparoscopic appendectomy is recommended for the treatment of complicated appendicitis in children. Pediatr Surg Int 2008;24:303-5.
- 11. Taqi E, Al Hadher S, Ryckman J, et al. Outcome of laparoscopic appendectomy for perforated appendicitis in children. J Pediatr Surg 2008;43:893-5.
- Wang X, Zhang W, Yang X, et al. Complicated appendicitis in children: is laparoscopic appendectomy appropriate? A comparative study with the open appendectomy—our experience. J Pediatr Surg 2009;44:1924-7.
- 13. Van den Boom AL, Gorter RR, van Haard PM, Doornebosch PG, Heij HA, Dawson I.The impact of disease severity, age and surgical approach on the outcome of acute appendicitis in children. Pediatr Surg Int. 2015;31:339-45.
- Zhang S, Du T, Jiang X, Song C. Laparoscopic Appendectomy in Children With Perforated Appendicitis: A Meta-Analysis. Surg Laparosc Endosc Percutan Tech. 2017 ;27:262-266.
- Phillips S, Walton JM, Chin I, Farrokhyar F, Fitzgerald P, Cameron B. Ten-year experience with pediatric laparoscopic appendectomy--are we getting better? J Pediatr Surg. 2005 ;40:842-5.
- 16. Little DC, Custer MD, May BH, et al. Laparoscopic appendectomy: an unnecessary and expensive procedure in children? J Pediatr Surg 2002;37:310-7.